World Journal of *Clinical Cases*

World J Clin Cases 2022 October 16; 10(29): 10391-10822





Published by Baishideng Publishing Group Inc

W J C C World Journal of Clinical Cases

Contents

Thrice Monthly Volume 10 Number 29 October 16, 2022

STANDARD AND CONSENSUS

Baishideng's Reference Citation Analysis database announces the first Article Influence Index of 10391 multidisciplinary scholars

Wang JL, Ma YJ, Ma L, Ma N, Guo DM, Ma LS

REVIEW

10399 Cholecystectomy for asymptomatic gallstones: Markov decision tree analysis Lee BJH, Yap QV, Low JK, Chan YH, Shelat VG

10413 Liver transplantation for hepatocellular carcinoma: Historical evolution of transplantation criteria Ince V. Sahin TT. Akbulut S. Yilmaz S

MINIREVIEWS

Prostate only radiotherapy using external beam radiotherapy: A clinician's perspective 10428 Lee JW, Chung MJ

ORIGINAL ARTICLE

Retrospective Study

- 10435 Age-adjusted NT-proBNP could help in the early identification and follow-up of children at risk for severe multisystem inflammatory syndrome associated with COVID-19 (MIS-C) Rodriguez-Gonzalez M, Castellano-Martinez A
- 10451 Clinicopathological characteristics and prognosis of gastric signet ring cell carcinoma Tian HK, Zhang Z, Ning ZK, Liu J, Liu ZT, Huang HY, Zong Z, Li H
- Development and validation of a prognostic nomogram for decompensated liver cirrhosis 10467 Zhang W, Zhang Y, Liu Q, Nie Y, Zhu X

Observational Study

10478 Effect of medical care linkage-continuous management mode in patients with posterior circulation cerebral infarction undergoing endovascular interventional therapy

Zhu FX, Ye Q

10487 Effect of the COVID-19 pandemic on patients with presumed diagnosis of acute appendicitis Akbulut S, Tuncer A, Ogut Z, Sahin TT, Koc C, Guldogan E, Karabulut E, Tanriverdi ES, Ozer A



World Journal of Clinical Cases

Contents

Thrice Monthly Volume 10 Number 29 October 16, 2022

EVIDENCE-BASED MEDICINE

10501 Delineation of a SMARCA4-specific competing endogenous RNA network and its function in hepatocellular carcinoma

Zhang L, Sun T, Wu XY, Fei FM, Gao ZZ

SYSTEMATIC REVIEWS

Comparison of laboratory parameters, clinical symptoms and clinical outcomes of COVID-19 and 10516 influenza in pediatric patients: A systematic review and meta-analysis

Yu B, Chen HH, Hu XF, Mai RZ, He HY

CASE REPORT

- Surgical treatment of bipolar segmental clavicle fracture: A case report 10529 Liang L, Chen XL, Chen Y, Zhang NN
- Multiple disciplinary team management of rare primary splenic malignancy: Two case reports 10535 Luo H, Wang T, Xiao L, Wang C, Yi H
- 10543 Klippel-Trenaunay-Weber syndrome with ischemic stroke: A case report Lee G, Choi T
- 10550 Vedolizumab in the treatment of immune checkpoint inhibitor-induced colitis: Two case reports Zhang Z, Zheng CQ
- 10559 Novel way of patent foramen ovale detection and percutaneous closure by intracardiac echocardiography: A case report

Han KN, Yang SW, Zhou YJ

- 10565 Treatment failure in a patient infected with Listeria sepsis combined with latent meningitis: A case report Wu GX, Zhou JY, Hong WJ, Huang J, Yan SQ
- 10575 Three-in-one incidence of hepatocellular carcinoma, cholangiocellular carcinoma, and neuroendocrine carcinoma: A case report

Wu Y, Xie CB, He YH, Ke D, Huang Q, Zhao KF, Shi RS

10583 Intestinal microbiome changes in an infant with right atrial isomerism and recurrent necrotizing enterocolitis: A case report and review of literature

Kaplina A, Zaikova E, Ivanov A, Volkova Y, Alkhova T, Nikiforov V, Latypov A, Khavkina M, Fedoseeva T, Pervunina T, Skorobogatova Y, Volkova S, Ulyantsev V, Kalinina O, Sitkin S, Petrova N

10600 Serratia fonticola and its role as a single pathogen causing emphysematous pyelonephritis in a non-diabetic patient: A case report

Villasuso-Alcocer V, Flores-Tapia JP, Perez-Garfias F, Rochel-Perez A, Mendez-Dominguez N

10606 Cardiac myxoma shedding leads to lower extremity arterial embolism: A case report Meng XH, Xie LS, Xie XP, Liu YC, Huang CP, Wang LJ, Zhang GH, Xu D, Cai XC, Fang X



	World Journal of Clinical Cases
Conter	Thrice Monthly Volume 10 Number 29 October 16, 2022
10614	Extracorporeal membrane oxygenation in curing a young man after modified Fontan operation: A case report
	Guo HB, Tan JB, Cui YC, Xiong HF, Li CS, Liu YF, Sun Y, Pu L, Xiang P, Zhang M, Hao JJ, Yin NN, Hou XT, Liu JY
10622	Wandering small intestinal stromal tumor: A case report
	Su JZ, Fan SF, Song X, Cao LJ, Su DY
10629	Acute mesenteric ischemia secondary to oral contraceptive-induced portomesenteric and splenic vein thrombosis: A case report
	Zhao JW, Cui XH, Zhao WY, Wang L, Xing L, Jiang XY, Gong X, Yu L
10638	Perioperative anesthesia management in pediatric liver transplant recipient with atrial septal defect: A case report
	Liu L, Chen P, Fang LL, Yu LN
10647	Multiple tophi deposits in the spine: A case report
	Chen HJ, Chen DY, Zhou SZ, Chi KD, Wu JZ, Huang FL
10655	Myeloproliferative neoplasms complicated with β -thalassemia: Two case report
	Xu NW, Li LJ
10663	Synchronous renal pelvis carcinoma associated with small lymphocytic lymphoma: A case report
	Yang HJ, Huang X
10670	<i>Leclercia adecarboxylata</i> infective endocarditis in a man with mitral stenosis: A case report and review of the literature
	Tan R, Yu JQ, Wang J, Zheng RQ
10681	Progressive ataxia of cerebrotendinous xanthomatosis with a rare c.255+1G>T splice site mutation: A case report
	Chang YY, Yu CQ, Zhu L
10689	Intravesical explosion during transurethral resection of bladder tumor: A case report
	Xu CB, Jia DS, Pan ZS
10695	Submucosal esophageal abscess evolving into intramural submucosal dissection: A case report
	Jiao Y, Sikong YH, Zhang AJ, Zuo XL, Gao PY, Ren QG, Li RY
10701	Immune checkpoint inhibitor-associated arthritis in advanced pulmonary adenocarcinoma: A case report
	Yang Y, Huang XJ
10708	Chondroid syringoma of the lower back simulating lipoma: A case report <i>Huang QF, Shao Y, Yu B, Hu XP</i>
10713	Tension-reduced closure of large abdominal wall defect caused by shotgun wound: A case report
10/13	Li Y, Xing JH, Yang Z, Xu YJ, Yin XY, Chi Y, Xu YC, Han YD, Chen YB, Han Y



	World Journal of Clinical Cases
Conter	ts Thrice Monthly Volume 10 Number 29 October 16, 2022
10721	Myocardial bridging phenomenon is not invariable: A case report
	Li HH, Liu MW, Zhang YF, Song BC, Zhu ZC, Zhao FH
10728	Recurrent atypical leiomyoma in bladder trigone, confused with uterine fibroids: A case report
	Song J, Song H, Kim YW
10735	Eczema herpeticum <i>vs</i> dermatitis herpetiformis as a clue of dedicator of cytokinesis 8 deficiency diagnosis: A case report
	Alshengeti A
10742	Cutaneous allergic reaction to subcutaneous vitamin K_1 : A case report and review of literature
	Zhang M, Chen J, Wang CX, Lin NX, Li X
10755	Perithyroidal hemorrhage caused by hydrodissection during radiofrequency ablation for benign thyroid nodules: Two case reports
	Zheng BW, Wu T, Yao ZC, Ma YP, Ren J
10763	Malignant giant cell tumors of the tendon sheath of the right hip: A case report
	Huang WP, Gao G, Yang Q, Chen Z, Qiu YK, Gao JB, Kang L
10772	Atypical Takotsubo cardiomyopathy presenting as acute coronary syndrome: A case report
	Wang ZH, Fan JR, Zhang GY, Li XL, Li L
10779	Secondary light chain amyloidosis with Waldenström's macroglobulinemia and intermodal marginal zone lymphoma: A case report
	Zhao ZY, Tang N, Fu XJ, Lin LE
10787	Bilateral occurrence of sperm granulomas in the left spermatic cord and on the right epididymis: A case report
	Lv DY, Xie HJ, Cui F, Zhou HY, Shuang WB
10794	Glucocorticoids combined with tofacitinib in the treatment of Castleman's disease: A case report
	Liu XR, Tian M
10803	Giant bilateral scrotal lipoma with abnormal somatic fat distribution: A case report
	Chen Y, Li XN, Yi XL, Tang Y
10811	Elevated procalcitonin levels in the absence of infection in procalcitonin-secretin hepatocellular carcinoma: A case report
	Zeng JT, Wang Y, Wang Y, Luo ZH, Qing Z, Zhang Y, Zhang YL, Zhang JF, Li DW, Luo XZ
	LETTER TO THE EDITOR
10817	"Helicobacter pylori treatment guideline: An Indian perspective": Letter to the editor
10017	Swarnakar R, Yadav SL
10820	Effect of gender on the reliability of COVID-19 rapid antigen test among elderly

Nori W, Akram W



Contents

Thrice Monthly Volume 10 Number 29 October 16, 2022

ABOUT COVER

Editorial Board Member of World Journal of Clinical Cases, Natalia Stepanova, DSc, MD, PhD, Academic Research, Chief Doctor, Full Professor, Department of Nephrology and Dialysis, State Institution "Institute of Nephrology of the National Academy of Medical Sciences of Ukraine", Kyiv 04050, Ukraine. nmstep88@gmail.com

AIMS AND SCOPE

The primary aim of World Journal of Clinical Cases (WJCC, World J Clin Cases) is to provide scholars and readers from various fields of clinical medicine with a platform to publish high-quality clinical research articles and communicate their research findings online.

WJCC mainly publishes articles reporting research results and findings obtained in the field of clinical medicine and covering a wide range of topics, including case control studies, retrospective cohort studies, retrospective studies, clinical trials studies, observational studies, prospective studies, randomized controlled trials, randomized clinical trials, systematic reviews, meta-analysis, and case reports.

INDEXING/ABSTRACTING

The WJCC is now abstracted and indexed in Science Citation Index Expanded (SCIE, also known as SciSearch®), Journal Citation Reports/Science Edition, Current Contents®/Clinical Medicine, PubMed, PubMed Central, Scopus, Reference Citation Analysis, China National Knowledge Infrastructure, China Science and Technology Journal Database, and Superstar Journals Database. The 2022 Edition of Journal Citation Reports® cites the 2021 impact factor (IF) for WJCC as 1.534; IF without journal self cites: 1.491; 5-year IF: 1.599; Journal Citation Indicator: 0.28; Ranking: 135 among 172 journals in medicine, general and internal; and Quartile category: Q4. The WJCC's CiteScore for 2021 is 1.2 and Scopus CiteScore rank 2021: General Medicine is 443/826.

RESPONSIBLE EDITORS FOR THIS ISSUE

Production Editor: Hua-Ge Yu; Production Department Director: Xiang Li; Editorial Office Director: Jin-Lei Wang.

NAME OF JOURNAL	INSTRUCTIONS TO AUTHORS
World Journal of Clinical Cases	https://www.wignet.com/bpg/gerinfo/204
ISSN	GUIDELINES FOR ETHICS DOCUMENTS
ISSN 2307-8960 (online)	https://www.wjgnet.com/bpg/GerInfo/287
LAUNCH DATE	GUIDELINES FOR NON-NATIVE SPEAKERS OF ENGLISH
April 16, 2013	https://www.wignet.com/bpg/gerinfo/240
FREQUENCY	PUBLICATION ETHICS
Thrice Monthly	https://www.wjgnet.com/bpg/GerInfo/288
EDITORS-IN-CHIEF Bao-Gan Peng, Jerzy Tadeusz Chudek, George Kontogeorgos, Maurizio Serati, Ja Hyeon Ku	PUBLICATION MISCONDUCT https://www.wjgnet.com/bpg/gerinfo/208
EDITORIAL BOARD MEMBERS	ARTICLE PROCESSING CHARGE
https://www.wjgnet.com/2307-8960/editorialboard.htm	https://www.wjgnet.com/bpg/gerinfo/242
PUBLICATION DATE	STEPS FOR SUBMITTING MANUSCRIPTS
October 16, 2022	https://www.wignet.com/bpg/GerInfo/239
COPYRIGHT	ONLINE SUBMISSION
© 2022 Baishideng Publishing Group Inc	https://www.f6publishing.com

© 2022 Baishideng Publishing Group Inc. All rights reserved. 7041 Koll Center Parkway, Suite 160, Pleasanton, CA 94566, USA E-mail: bpgoffice@wjgnet.com https://www.wjgnet.com



W J C C World Journal of Clinical Cases

Submit a Manuscript: https://www.f6publishing.com

World J Clin Cases 2022 October 16; 10(29): 10583-10599

DOI: 10.12998/wjcc.v10.i29.10583

ISSN 2307-8960 (online)

CASE REPORT

Intestinal microbiome changes in an infant with right atrial isomerism and recurrent necrotizing enterocolitis: A case report and review of literature

Aleksandra Kaplina, Ekaterina Zaikova, Artem Ivanov, Yulia Volkova, Tatiana Alkhova, Vladimir Nikiforov, Alexander Latypov, Marina Khavkina, Tatiana Fedoseeva, Tatiana Pervunina, Yulia Skorobogatova, Svetlana Volkova, Vladimir Ulyantsev, Olga Kalinina, Stanislav Sitkin, Natalia Petrova

Specialty type: Gastroenterology and hepatology

Provenance and peer review:

Unsolicited article; Externally peer reviewed.

Peer-review model: Single blind

Peer-review report's scientific quality classification

Grade A (Excellent): 0 Grade B (Very good): B, B Grade C (Good): C Grade D (Fair): 0 Grade E (Poor): 0

P-Reviewer: Wang J, China; Wang KW, China

Received: February 16, 2022 Peer-review started: February 16, 2022 First decision: April 10, 2022 Revised: April 20, 2022 Accepted: August 14, 2022

Article in press: August 14, 2022 Published online: October 16, 2022



Aleksandra Kaplina, Tatiana Fedoseeva, Natalia Petrova, Research Laboratory of Physiology and Diseases of Newborns, Almazov National Medical Research Centre, St. Petersburg 197341, Russia

Ekaterina Zaikova, Olga Kalinina, Research Laboratory of Autoimmune and Autoinflammatory Diseases, Almazov National Medical Research Centre, St. Petersburg 197341, Russia

Artem Ivanov, Vladimir Ulyantsev, International Laboratory of Computer Technologies, ITMO University, St. Petersburg 197101, Russia

Yulia Volkova, Alexander Latypov, Department of Cardiovascular Surgery for Children, Almazov National Medical Research Centre, St. Petersburg 197341, Russia

Tatiana Alkhova, Department of Neonatal Physiology with an ICU Ward, Almazov National Medical Research Centre, St. Petersburg 197341, Russia

Vladimir Nikiforov, Pediatric Cardiac Intensive Care Unit, Almazov National Medical Research Centre, St. Petersburg 197341, Russia

Marina Khavkina, Neonatal and Preterm Special Care Unit (2nd Stage Care), Almazov National Medical Research Centre, St. Petersburg 197341, Russia

Tatiana Pervunina, Institute of Perinatology and Pediatrics, Almazov National Medical Research Centre, St. Petersburg 197341, Russia

Yulia Skorobogatova, Express Laboratory of Perinatal Centre, Almazov National Medical Research Centre, St. Petersburg 197341, Russia

Svetlana Volkova, Clinical Diagnostic Laboratory, Almazov National Medical Research Centre, St. Petersburg 197341, Russia

Stanislav Sitkin, Epigenetics and Metagenomics Group, Institute of Perinatology and Pediatrics, Almazov National Medical Research Centre, St. Petersburg 197341, Russia

Stanislav Sitkin, Department of Internal Diseases, Gastroenterology and Dietetics, North-Western State Medical University named after I.I. Mechnikov, St. Petersburg 191015, Russia



Corresponding author: Stanislav Sitkin, MD, PhD, Associate Professor, Senior Researcher, Epigenetics and Metagenomics Group, Institute of Perinatology and Pediatrics, Almazov National Medical Research Centre, Akkuratova street, 2, St. Petersburg 197341, Russia. drsitkin@gmail.com

Abstract

BACKGROUND

Necrotizing enterocolitis (NEC) is a multifactorial disease that predominantly affects premature neonates. Intestinal dysbiosis plays a critical role in NEC pathogenesis in premature neonates. The main risk factor for NEC in term infants is mesenteric hypoperfusion associated with ductaldependent congenital heart disease (CHD) that eventually leads to intestinal ischemia. The incidence of NEC in neonates with critical CHD is 6.8%-13%. However, the role of the intestinal microbiome in NEC pathogenesis in infants with ductal-dependent CHD remains unclear.

CASE SUMMARY

A male term neonate with right atrial isomerism underwent modified Blalock-Taussig shunt placement on the 14th day of life and had persistent mesenteric hypoperfusion after surgery. The patient had episodes of NEC stage IIA on the 1st and 28th days after cardiac surgery. Fecal microbial composition was analyzed before and after cardiac surgery by sequencing region V4 of the 16S rRNA gene. Before surgery, species belonging to genera Veillonella and Clostridia and class Gammaproteobacteria were detected, Bifidobacteriaceae showed a low abundance. The first NEC episode was associated with postoperative hemodynamic instability, intestinal ischemiareperfusion injury during cardiopulmonary bypass, and a high abundance of Clostridium paraputrificum (Clostridium sensu stricto I) (56.1%). Antibacterial therapy after the first NEC episode resulted in increased abundance of Gammaproteobacteria, decreased abundance of Firmicutes, and low alpha diversity. These changes in the microbial composition promoted the growth of *Clostridium sensu stricto I* (72.0%) before the second NEC episode.

CONCLUSION

A high abundance of *Clostridium sensu stricto I* and mesenteric hypoperfusion may have contributed to NEC in the present case.

Key Words: Necrotizing enterocolitis; Congenital heart disease; Ivemark syndrome; Heterotaxy; Right atrial isomerism; Intestinal microbiome; Case report

©The Author(s) 2022. Published by Baishideng Publishing Group Inc. All rights reserved.

Core Tip: Right atrial isomerism is associated with severe congenital heart disease, abnormal arrangement of internal organs, and asplenia/spleen hypoplasia. Infants with right atrial isomerism palliated with the systemic-to-pulmonary shunt have a "diastolic steal" of mesenteric blood flow, which increases the risk of necrotizing enterocolitis (NEC). The role of the microbiome in cardiogenic NEC remains unclear. This case report highlights possible interactions between dynamic changes in the fecal microbiome before and after cardiac surgery and development of recurrent NEC, based on hemodynamic changes, mesenterial perfusion, and antibacterial treatment in an asplenic infant with right atrial isomerism who underwent palliative cardiac surgery.

Citation: Kaplina A, Zaikova E, Ivanov A, Volkova Y, Alkhova T, Nikiforov V, Latypov A, Khavkina M, Fedoseeva T, Pervunina T, Skorobogatova Y, Volkova S, Ulyantsev V, Kalinina O, Sitkin S, Petrova N. Intestinal microbiome changes in an infant with right atrial isomerism and recurrent necrotizing enterocolitis: A case report and review of literature. World J Clin Cases 2022; 10(29): 10583-10599 URL: https://www.wjgnet.com/2307-8960/full/v10/i29/10583.htm DOI: https://dx.doi.org/10.12998/wjcc.v10.i29.10583

INTRODUCTION

Necrotizing enterocolitis (NEC) is a severe multifactorial disease that predominantly affects premature infants of gestational age less than 29 wk. NEC in premature neonates represents 70%-90% of all NEC cases^[1]. On account of the immaturity of the intestinal epithelium in premature neonates, NEC in



neonates is characterized by intestinal inflammation and hyperactivation of Toll-like receptor-4 of the intestinal wall by lipopolysaccharides present in gram-negative bacteria^[2].

The first cases of NEC in term neonates with congenital heart disease (CHD) were described by Polin et al^[3] in 1976. The incidence of NEC in neonates with ductal-dependent CHD varies between 6.8% and 13%[4], and the mortality rate of NEC in neonates with CHD is twice that in neonates who do not have CHD (24.4% vs 11.8%)[5]. In infants with CHD, the main risk associated with NEC is "diastolic steal" of mesenteric blood flow that leads to intestinal ischemia^[6]. In addition, decreased arterial blood oxygenation contributes to intestinal hypoxia[7]. The other known risk factors associated with NEC in neonates with CHD are earlier gestational age, single ventricle defect (SV), hypoplastic left heart syndrome, truncus arteriosus, the need for high doses of prostaglandin E1 (> 50 ng/kg/min), and episodes of systemic hypoperfusion or shock[8].

Many studies have analyzed the role of the intestinal microbiome composition in the development of NEC in premature infants, however, the role of the intestinal microbiome in the pathogenesis of NEC in neonates with CHD remains unclear. A literature search with the search terms "microbiome", "congenital heart disease", and "neonates" yielded six papers[6,9-13]: Two of these were reviews that focused on the role of the microbiome in the pathogenesis of NEC[6,11], but none of the six studies focused on the composition of the intestinal microbiome in neonates with CHD and NEC. In adults undergoing heart surgery, intestinal dysbiosis in the preoperative period is associated with the risk of NEC after heart surgery[14].

Some of the most severe cases of CHD are typically characterized by right atrial isomerism associated with SV, common atrium, common atrioventricular valve, pulmonary artery stenosis/atresia, and abnormal atrioventricular connection abnormalities[15]. Right atrial isomerism (Ivemark syndrome or heterotaxy syndrome), which was first described by Ivemark[16] in 1955, is characterized by abnormal arrangement of the internal organs, asplenia or hypoplasia of the spleen, midline liver, and the presence of three lobes in each lung. Ivemark syndrome occurs in 1 out of 10000 to 1 out of 40000 live births[17]. Patients with SV undergo staged cardiac surgery. The first stage in infants with SV and pulmonary artery stenosis is systemic-to-pulmonary shunt placement (modified Blalock-Taussig shunt/mBTS). The mBTS placement could require the use of cardiopulmonary bypass (CPB) depending on the anatomy of CHD. Infants palliated with the systemic-to-pulmonary shunt have reverse diastolic blood flow in the superior mesenteric artery^[6], which increases the risk of NEC.

The present study describes the case of a neonate with right atrial isomerism (Ivemark or heterotaxy syndrome) who was palliated with mBTS on the 14th day of life (DOL) and subsequently developed two episodes of NEC IIA after the surgical procedure. The aim of this study was to analyze the dynamics of the intestinal microbiome composition in this infant by sequencing the V4 region of the small subunit ribosomal RNA (16S rRNA) gene of bacteria in serial fecal samples obtained before and after surgery for CHD

To define the stage of NEC, the criteria of Bell *et al* modified by Kliegman and Walsh[18] were used. NEC was treated according to clinical guidelines approved by the Russian Federation for the diagnosis and treatment of newborns with NEC[19]. The results of 16S rRNA gene-based microbiota profiling were obtained after the patient's discharge and did not influence treatment decisions.

CASE PRESENTATION

Chief complaints

A male term infant with right atrial isomerism underwent right-sided mBTS (3.5 mm) placement on DOL 14. The infant developed two episodes of NEC IIA after surgical treatment of CHD: On the first postoperative day (POD) 1 (DOL 15) and POD 28 (DOL 42). Green-colored gastric residuals with a volume of 6 mL were noted on POD 1 (DOL 15); the infant was placed on nil per os (NPO) at the time.

History of present illness

A male neonate with right atrial isomerism was born to a 19-year-old primiparous mother via spontaneous delivery at 40 wk of gestation (Figure 1). The patient was born at Almazov National Medical Research Centre. His Apgar score was 7 and 8 at 1 and 5 min of life, respectively; birth weight, 3430 g; height, 50 cm. Right atrial isomerism (right-sided heart, pulmonary artery atresia, common atrioventricular valve, and asplenia) was suspected based on the prenatal ultrasound findings obtained at the 24th week of gestation. After birth, the neonate was admitted to the neonatal intensive care unit. Postnatal echocardiography and computed tomography confirmed CHD (Table 1 and Figure 2). Intravenous prostaglandin E1 infusion at a dose of 30 ng/kg/min was commenced. The patient did not require respiratory or inotropic support before CHD correction. Enteral feeding was initiated from DOL 1 through oral administration of 10 mL of preterm formula every 3 h to provide supplemental protein and energy. Breast milk (BM) was added on DOL 2, and BM fortification was started on DOL 5. Moderate abdomen distention was noted on DOL 6, and feeding volume was not increased (Figure 3). Complete blood count (CBC) and C-reactive protein (CRP) were within the normal ranges before cardiac surgery [white blood cell (WBC) count, 13.4×10^9 /L; CRP, 4 mg/L], and antibiotics were not



Table 1 Baseline characteristics of the patient							
Characteristics	Description						
CHD (according to echocardiography and CT results)	Right-sided heart. Double-inlet single ventricle. Common atrium. Malposition of the great arteries. Complete, unbalanced common atrioventricular valve. Right pulmonary artery stenosis. Double superior vena cava. Total, anomalous pulmonary venous return to the left superior vena cava (supracardiac type)						
Noncardiac congenital anomalies (according to CT and abdominal ultrasound imaging)	Tracheal and esophageal displacement to the vertebral column. Tracheal narrowing to 4 mm × 2 mm at the level of the brachiocephalic trunk. Symmetrical liver. Asplenia. Common origin of the celiac trunk and superior mesenteric artery from the abdominal aorta. Right-sided aortic arch, right descending aorta						

CHD: Congenital heart disease; CT: Computed tomography.

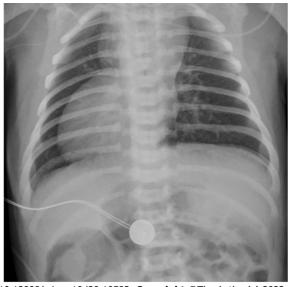

DOI: 10.12998/wjcc.v10.i29.10583 Copyright ©The Author(s) 2022.

Figure 1 Chest radiograph of the patient taken on the first day of life. The radiograph depicts right-sided heart and symmetrical liver.

administered. The results of a stool sample culture done on DOL 10 was negative, but oral swab culture revealed growth of *Staphylococcus hominis*.

Right-sided mBTS (3.5 mm) placement was performed on DOL 14 (Table 2). During the operation, right atrial isomerism was confirmed. Two open arterial ducts flowing into the pulmonary arteries from the aortic arch and the brachiocephalic trunk were found. Perioperative prophylaxis with cefuroxime was administered intravenously at a dose of 50 mg/kg 30 min before surgery, and after surgery, it was administered at a dose of 50 mg/kg every 8 h (three times), according to relevant national[20] and international guidelines[21].

History of the first episode of NEC

The patient's condition deteriorated 45 min after the end of mBTS placement and he exhibited signs of cardiogenic shock: Oxygen saturation (SpO₂) dropped to 50% and arterial hypotension (58/28 mmHg) occurred during inotropic therapy with a maximal allowable dose of epinephrine ($0.5 \ \mu g/kg/min$) and dobutamine ($5 \ \mu g/kg/min$). Considering the ineffectiveness of the therapy, norepinephrine was added with dose escalation from 0.2 to 0.4 $\ \mu g/kg/min$. This led to a blood pressure increase to 88/40 mmHg, after which the dose of epinephrine was decreased to 0.3 $\ \mu g/kg/min$. SpO₂ increased to 71%, but was still low.

During resternotomy, a small amount of liquid blood in the pericardial cavity was revealed, without signs of shunt dysfunction. Delayed closure of the sternotomy wound was performed 22 h later. Diastolic steal of mesenteric blood flow persisted after the palliative cardiac surgery (Table 3). Green-colored gastric content with a residual volume of 6 mL was noted on POD 1 (DOL 15) while the patient was kept at NPO. NEC was suspected.

History of past illness

This is not applicable in the present case.

Table 2 Characteristics of cardiac surgery and the postoperative period	
Characteristics	Values
Cardiopulmonary bypass duration (min)	105
Aortic cross-clamp during operation	Not performed
Mechanical ventilation duration after cardiac surgery (h)	95
Inotrope therapy duration (number of postoperative days)	4
Length of stay in the cardiac intensive care unit (d)	6
Length of stay after cardiac surgery (number of postoperative days)	55

Table 3 Resistive index of the visceral arteries according to Doppler ultrasonography

	Postoperative day (day of life)									
Parameters	(4)	1 (15)	5 (19)							
	- (1)	Course of the first episode of NEC stage IIA								
RI AbdAo	> 1.0	> 1.0	1.17							
RI celiac trunk	0.9	1.05	Not evaluated because patient exhibited anxiety							
RI SMA	0.86	1.05								
Conclusion	Holodiastolic flow reversal in AbdAo	Holodiastolic flow reversal in AbdAo, celiac trunk, SMA	Holodiastolic flow reversal in AbdAo							

DOL: Day of life; POD: Postoperative day; RI: Resistive index; AbdAo: Abdominal aorta; SMA: Superior mesenteric artery; NEC: Necrotizing enterocolitis.

Personal and family history

The mother and father of the patient were healthy. Bacterial culture of the cervix in the third trimester of pregnancy revealed abundant growth of *Escherichia coli* (*E. coli*) Placental histological examination revealed chorio-deciduitis.

Physical examination

The patient was sedated and treated with analgesics after cardiac surgery. His temperature was normal (36.7 °C), but he needed inotropic support and corticosteroid supplementation to maintain hemodynamic stability (epinephrine: 0.15 mg/kg/min, hydrocortisone: 25 mg/kg/d), as well as assisted ventilation. SpO₂ was 85%; the target SpO₂ is > 75% in infants with SV. The heart rate was 187 beats per minute (tachycardia, target values is 100-180 beats per minute), arterial blood pressure was maintained normal by inotropic support (82/37 mmHg). The abdomen was moderately distended, but not tender on palpation and did not exhibit peristalsis.

Laboratory examinations

The WBC and neutrophil counts and CRP levels were much higher than normal for two days after surgery (Table 4). Gastric culture performed on POD 5 (DOL 19) revealed abundant growth of *Enterococcus faecalis* (sensitive to ampicillin, gentamicin, and vancomycin). Blood and fecal cultures revealed no microbial growth. Leukocytosis (based on the CBC results) increased on POD 6 and 7 (DOL 20 and 21) (Table 4). A pharynx smear culture on POD 5 (DOL 19) revealed growth of *E. coli* (sensitive to gentamicin and piperacillin/tazobactam, resistant to ampicillin/sulbactam).

Imaging examinations

Diastolic steal of mesenteric blood flow persisted after palliative cardiac surgery according to Doppler ultrasonography of the visceral arteries (Table 3).

Abdominal ultrasound examination on POD 1 (DOL 15) revealed pneumatosis, thickening of the intestinal wall (up to 2 mm), and absence of peristalsis. There was no free gas in the abdominal cavity according to a radiograph taken on POD 1 (DOL 15). According to abdominal ultrasound data obtained on POD 5 (DOL 19), there were still signs of NEC IIA: Thickening of the intestinal walls to 1.5-2.0 mm and focal pneumatosis of the intestinal wall. However, ultrasound signs of NEC were absent on POD 11 (DOL 25).

Table 4 Complete blood count and C-reactive protein values before cardiac surgery and during the first episode of necrotizing enterocolitis

		Postopera	Postoperative day (day of life)						
Parameters	- (9)	1 (15)	2 (16)	3 (17)	4 (18)	5 (19)	6 (20)	7 (21)	
		Course of the first episode of NEC IIA							
Hemoglobin, g/L	147	171	148	135	134	148	157	154	
Red blood cells, 10 ¹² /L	3.95	5.54	4.85	4.39	4.38	4.83	5.19	5.11	
Platelets, 10 ⁹ /L	559	154	144	152	158	208	263	289	
White blood cells, 10 ⁹ /L	13.4	19.5	24.7	18.7	11.1	12.7	17.6	18.4	
Normoblasts per 100 white blood cells				2	6		2		
Metamyelocytes, %					1				
Myelocytes, %							1		
Stab neutrophils, %		11	9		1		2	2	
Segmented neutrophils, %	25	66	80	79	50	40	35	41	
Eosinophils, %	3				1	9	2	2	
Basophils, %						1			
Monocytes, %	16	13	3	7	10	13	11	26	
Lymphocytes, %	53	10	8	14	37	37	49	30	
C-reactive protein, mg/L	4	78	181	61	38	21	16	16	

The reference range of C-reactive protein is 0-10 mg/L. NEC: Necrotizing enterocolitis.

Further diagnostic work-up: 16S rRNA gene-based fecal microbiota profiling

Composition analysis of the fecal microbiota: Samples for 16S rRNA gene-based microbiota profiling were obtained before surgical treatment of CHD, on the 7th day of life (DOL 7) and DOL 14, as well as after surgical treatment of CHD, on POD 8 (DOL 22), POD 21 (DOL 35), and POD 29 (DOL 43) (Table 5). Samples were obtained from a diaper, collected in a sterile collection tube, and stored at -40 °C until analysis.

Total DNA was extracted from 0.25 g of feces using the QIAamp Power Fecal DNA Kit (Qiagen, Hilden, Germany) according to the manufacturer's instructions. The fecal microbiota profiles were determined by sequencing the V4 region of the 16S rRNA gene with the NEXTflex™ 16S V4 Amplicon-Seq Kit 2.0 (PerkinElmer, Inc., Waltham, MA, United States). Sequencing was done on the Illumina MiSeq platform using MiSeq Reagent Kit v2 (500 cycles) (Illumina Inc., San Diego, CA, United States).

The sequences obtained were processed using QIIME 2 version 2020.11.1 (https://doi.org/10.1038/ s41587-019-0209-9). Amplicon sequence variants were detected using DADA2 (https://doi.org/ 10.1038/nmeth.3869) via the QIIME plugin, without truncation of the forward and reverse reads and under other default parameters. Taxonomy was assigned using the q2-feature-classifier plugin (https://doi.org/10.1186/s40168-018-0470-z) by applying the pre-trained Naive Bayes classifier on the SILVA v.138 NR 99 database (https://doi.org/10.1093/nar/gks1219) for the V4 region, bound by the 515F/806R primer pair. Interactive visualization of taxonomy was performed with the "QIIME taxa barplot" method. Alpha diversity was calculated using the q2-diversity plugin, Chao1 index, and Shannon diversity index.

Composition of intestinal microbiota before surgical treatment of CHD and before onset of the first NEC episode: At a genus level, a high abundance of Veillonella (44.9%) was noted on DOL 7, but this decreased to 3.1% by DOL 14 (Figure 4 and Table 6). Despite feeding with expressed BM, a paucity of Bifidobacterium (3.8%) (Actinobacteria) was revealed before surgical treatment of CHD. Escherichia/Shigella species remained in the fecal samples on DOL 7 and DOL 14 (38.8% and 24.8%, respectively). Clostridium bacteria were not detected on DOL 7. However, before the first NEC episode, which developed on POD 1 (DOL 15), the prevalence of *Clostridium sensu stricto I* (57.8%), represented by Clostridium paraputrificum (C. paraputrificum) (56.1%), was noted on DOL 14.

Composition of intestinal microbiota in the early postoperative period after surgical treatment of CHD: Low alpha diversity of bacteria was revealed on POD 8 (DOL 22), during the period in which antibacterial therapy was being administered for the first episode of NEC [after ampicillin/sulbactam

Table 5 Time points of the microbiological examinations and fecal sampling for 16S rRNA gene-based microbiota profiling											
Eveninations	Postoperative day (day of life)										
Examinations	- (2)	- (7)	- (10)	- (14)	5 (19)	8 (22)	18 (32)	21 (35)	29 (43)	35 (49)	40 (54)
16S rRNA gene-based microbiota profiling	-	+	-	+	-	+	-	+	+	-	-
Fecal culture	-	-	+	-	+	+	+	-	-	+	+
Gastric content culture	-	-	-	-	+	-	+	-	-	-	-
Pharynx smear culture	-	-	+	+	+	-	+	-	-	+	+
Blood culture	+	-	-	+	+	-	-	-	+	-	-

Table 6 Results of 16S rRNA		and filler as here a sub-of-filler and	
I ADIA & RACINE OF THE PRIMA	nono-nacod tocal microhiota r	Arotiling in corial tocal	camples of the heonate
	dene-based lecal iniciobiola i	nomina in Schartecar	Samples of the neonate

POD (DOL)	Class level	Family level	Genus level
Before surgical tr	eatment of CHD (DOL 7) - feeding	with fortified BM with preterm formula adde	d (because of low BM supply)
- (7)	Negativicutes 44.9%	Veillonellaceae 44.9%	Veillonella 44.9%
	Gammaproteobacteria 41.1%	Enterobacteriaceae 38.8% Pasteurellaceae 2.3%	Escherichia/Shigella 38.8%
	Bacilli 12.3%	Streptococcaceae 8.0% Enterococcaceae 4.3%	Streptococcus 8.0% Enterococcus 4.3%
	eatment of CHD (DOL 14) – before because of low BM supply)	the first episode of NEC stage IIA on POD 1 (DOL 15) Feeding with fortified BM with preterm
- (14)	Clostridia 57.8%	Clostridiaceae 57.8%	Clostridium sensu stricto I 57.8% ¹ Clostridium parapu- trificum 56.1%
	Gammaproteobacteria 29.6%	Enterobacteriaceae 24.8% Pasteurellaceae 4.8%	Escherichia/Shigella 24.8% Actinobacillus 4.8%
	Bacilli 5.7%	Streptococcaceae 5.7%	Streptococcus 5.7%
	Actinobacteria 3.8%	Bifidobacteriaceae 3.8%	Bifidobacterium 3.8%
	Negativicutes 3.1%	Veillonellaceae 3.1%	Veillonella 3.1%
	– after ampicillin/sulbactam therap ted (POD 7-14) (nil per os)	by (POD 1-7) and metronidazole therapy (POD	2-6) had been completed and piperacillin/tazobactam
8 (22)	Gammaproteobacteria 99.8%	Enterobacteriaceae 99.8%	Escherichia/Shigella 99.8%
	Clostridia 0.2%	Ruminococcaceae 0.2%	¹ Ruminococcus bucirculans 0.2%
POD 21 (DOL 35)) – 7 d after the antibacterial therap	y was completed on POD 14 Feeding with hyd	lrolyzed formula
21 (35)	Clostridia 58.0%	Clostridiaceae 56.9% Lachnospiraceae 1.1%	Clostridium sensu stricto I 56.9% Anaerostripes 1.1%
	Gammaproteobacteria 38.7%	Enterobacteriaceae 38.7%	Escherichia/Shigella 38.7%
	Bacilli 3.2%	Enterococcaceae 3.2%	Enterococcus 3.2%
POD 29 (DOL 43) formula dotation		ond episode of NEC IIA Feeding before NEC II	IA onset: Expressed BM (from DOL 37) with hydrolyzed
29 (43)	Clostridia 72.0%	Clostridiaceae 72.0%	Clostridium sensu stricto I 72.0%
	Gammaproteobacteria 22.7%	Enterobacteriaceae 19.8% Pasteurellaceae 2.9%	Escherichia/Shigella 18.1%
	Negativicutes 5.3%	Veillonellaceae 5.3%	Veillonella 5.3%

¹Species level.

POD: Postoperative day; DOL: Day of life; CHD: Congenital heart disease; BM: Breast milk; NEC: Necrotizing enterocolitis.

(POD 1-7) and metronidazole therapy (POD 2-6) had been completed and piperacillin/tazobactam therapy (POD 7-14) was initiated] (Figure 5). The intestinal microbial composition changed at the phylum level: The abundance of Firmicutes decreased from 66.6% to 0.2%, and the proportion of Proteobacteria increased from 29.6% to 99.8% (Table 6).

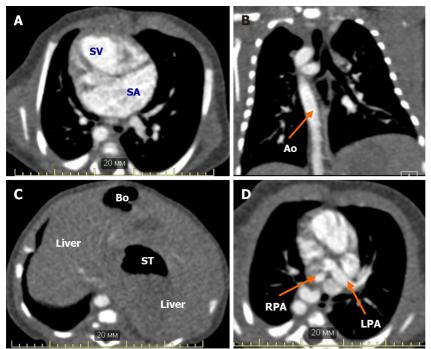

DOI: 10.12998/wjcc.v10.i29.10583 Copyright ©The Author(s) 2022.

Figure 2 Computed tomography images of the patient with right atrial isomerism before cardiac surgery. A: Single ventricle, common atrium; B: Right descending aorta; C: Symmetrical liver, asplenia; stomach, bowel; D: Right pulmonary artery stenosis, left pulmonary artery. SV: Single ventricle; SA: Common atrium; RPA: Right pulmonary artery; LPA: Left pulmonary artery; Ao: Right descending aorta; ST: Stomach; Bo: Bowel.

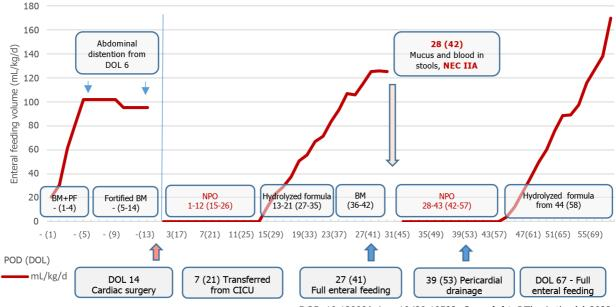

DOI: 10.12998/wjcc.v10.i29.10583 Copyright ©The Author(s) 2022.

Figure 3 Enteral feeding volume of the infant with right atrial isomerism before and after modified Blalock-Taussig shunt placement. POD: Postoperative day; DOL: Day of life; BM: Breast milk; PF: Preterm formula; NPO: Nil per os; NEC: Necrotizing enterocolitis; CICU: Cardiac intensive care unit.

> Fecal cultures showed no bacterial growth before and after surgical treatment of CHD (Table 7). The absence of growth was probably associated with the predominance of anaerobic bacteria, which cannot be detected by routine culture.

The second NEC episode

Chief complaints: The infant presented with mucus and blood in the stool and post-feeding anxiety on POD 28 (DOL 42).

Table 7 I	Table 7 Results of bacterial cultures and 16S rRNA gene-based fecal microbiota profiling									
POD (DOL)	Fecal microbiome at the genus level, 16S rRNA	Fecal culture	Gastric culture	Pharynx smear culture	Blood culture	Antibacterial therapy				
- (2)	-	-	-	-	No growth	No				
- (7)	Escherichia/Shigella, Veillonella, Strepto- coccus, Enterococcus	-	-	-	-	No				
- (10)	-	No growth	-	Staphylococcus hominis	-	No				
- (14)	Clostridium sensu stricto I, Escherichia/Shigella, Streptococcus, Actinobacillus, Bifidobacterium, Veillonella	-	-	No growth	No growth	CUR: POD 0-1 (periop- erative prophylaxis)				
5 (19)	-	No growth	Enterococcus faecalis R: TET	Escherichia coli S: CUR, PIT, GEN R: AMS	No growth	NEC IIA AMS: POD 1-7; MET: POD 2-6 GEN+PIT: POD 7-14				
8 (22)	Escherichia/Shigella, Ruminococcus	No growth	-	-	-	1007-14				
18 (32)	-	No growth	No growth	Streptococcus oralis	-	No				
21 (35)	Clostridium sensu stricto I, Escherichia/Shigella, Enterococcus	-	-	-	-	No				
29 (43)	Clostridium sensu stricto I, Escherichia/Shigella, Veillonella	-	-	-	No growth	NEC IIA No				
35 (49)	-	No growth	-	Streptococcus mitis, Rothia mucilaginosa	-	No				
40 (54)	-	No growth	-	No growth	-	No				

"-": Examination was not carried out; POD: Postoperative day; DOL: Day of life; S: Sensitivity; R: Resistance; NEC: Necrotizing enterocolitis; antibiotics (according to EUCAST, ver. 10.0, 2020): CUR: Cefuroxime; PIT: Piperacillin/tazobactam; GEN: Gentamicin; AMS: Ampicillin/sulbactam; TET: Tetracycline; MET: Metronidazole.



DOI: 10.12998/wjcc.v10.i29.10583 **Copyright** ©The Author(s) 2022.

Figure 4 Taxa plot demonstrating relative abundance at the species level in feces of the infant before and after modified Blalock-Taussig shunt placement. The patient had episodes of necrotizing enterocolitis on postoperative days 1 (day 15 of life) and 28 (day 42 of life). The relative abundances of intestinal microbiome species in serial fecal samples of the neonate are shown.

History of present illness: After the first NEC episode, enteral feeding was started on POD 13 (DOL 27). Full enteral feeding was achieved on POD 27 (DOL 41) (Figure 3). Before onset of the second NEC episode on POD 28 (DOL 42), the infant received full enteral feeding predominantly with expressed BM (Figure 3).

History of past illness: The patient had the first episode of NEC IIA after surgical treatment of CHD on POD 1 (DOL 15).

Physical examination: The infant presented on POD 28 (DOL 42) with mucus and blood in the stool and post-feeding anxiety. He was hemodynamically stable and did not require inotropic or respiratory support. The patient received oral antiplatelet therapy with aspirin (5 mg/kg/d) to prevent shunt thrombosis. The heart rate was 154 beats per minute, and SpO₂ was 84%. The abdomen was bloated and moderately painful on palpation, but was not tender. Peristalsis was noted.

Zaisbidena® WJCC | https://www.wjgnet.com

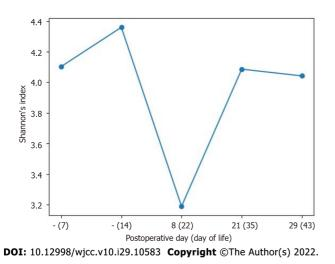

Figure 5 Microbiota diversity (Shannon diversity index) in serial fecal samples of the neonate with right atrial isomerism before and after

modified Blalock-Taussig shunt placement. The patient had episodes of necrotizing enterocolitis on postoperative days 1 (day 15 of life) and 28 (day 42 of life). The Shannon diversity indexes of intestinal microbiota in serial fecal samples of the neonate are shown.

> Laboratory examinations: CBC on POD 29 (DOL 43) revealed neutrophilia (60%), but the CRP levels were normal (Table 8). The laboratory findings were normal on POD 32 (DOL 46) and POD 36 (DOL 50). Blood and fecal cultures revealed no microbial growth. Pharynx smear culture revealed moderate growth of Streptococcus mitis and Rothia mucilaginosa.

> Imaging examinations: Abdomen ultrasound examination performed on POD 29 (DOL 43) revealed signs of NEC IIA: Pneumatosis intestinalis, dilation of the bowel loops to 13-15 mm, and decreased peristalsis. No free gas in the abdominal cavity was detected on a radiograph that was taken (Figure 6). Abdominal ultrasound examination performed on the 16th day after NEC onset (DOL 58) showed no signs of NEC, so enteral feeding with hydrolyzed formula was started.

> Composition of intestinal microbiota in the late postoperative period after surgical treatment of CHD and at onset of the second NEC episode: After the end of antibacterial therapy for the first episode of NEC (ampicillin/sulbactam course on POD 1-7, metronidazole on POD 2-6, and piperacillin/ tazobactam and gentamicin POD 7-14), the proportion of Clostridium sensu stricto I increased again on POD 21 (DOL 35) to 56.9%.

> The abundance of *Clostridium sensu stricto I* was the highest (72.0%) on POD 29 (DOL 43), after onset of the second episode of NEC IIA (Figure 4 and Table 6). Clostridium difficile (Clostridioides difficile) was not detected in any of the fecal samples. Two weeks after completion of the antibiotic course, Veillonella species were detected again (5.3%) on POD 29 (DOL 43).

FINAL DIAGNOSIS

Based on ultrasound findings, clinical data, and the results of 16S rRNA gene-based fecal microbiota profiling, the final diagnosis was recurrent NEC in infant with CHD associated with a high abundance of Clostridium sensu stricto I.

TREATMENT

The first NEC episode

Antibacterial therapy with ampicillin/sulbactam was started (150 mg/kg/d two times a day, intravenously administered) from POD 1[22], and was intensified with metronidazole (an initial dose of 15 mg/kg that was reduced to 7.5 mg/kg and administered every 12 h) according to the national guidelines for the treatment of NEC[19,23]. According to the abdominal ultrasound data obtained on POD 5 (DOL 19), the signs of NEC IIA remained. Further, leukocytosis increased on POD 6 and 7 (DOL 20 and 21) (Table 4). A pharynx smear culture on POD 5 (DOL 19) revealed growth of E. coli (sensitive to gentamicin and piperacillin/tazobactam, resistant to ampicillin/sulbactam). Antibacterial therapy was changed to gentamicin (4 mg/kg every 24 h)[23] and piperacillin/tazobactam (90 mg/kg every 8 h) on POD 7 (DOL 21).



Table 8 Complete blood count and C-reactive protein values before and during the second episode of necrotizing enterocolitis

	Postoperative day (day of life)/day after the pericardial drainage procedure									
Parameters	26 (40)	29 (43)	32 (46)	36 (50)	40 (54)/1	41 (55)/2	43 (57)/4			
	26 (40)	Course of the second episode of NEC IIA								
Hemoglobin, g/L	136	132	139	155	124	115	122			
Red blood cells, $10^{12}/L$	4.6	4.4	4.6	5.2	4.1	3.8	4.1			
Platelets, 10 ⁹ /L	461	554	139	331	216	141	236			
White blood cells, $10^9/L$	7.6	9.7	13.6	8.8	17.5	21.9	14.3			
Stab neutrophils, %				1	1		1			
Segmented neutrophils, %	27	60	20	19	55	50	28			
Eosinophils, %	3	4	3	1		2	1			
Basophils, %				1						
Monocytes, %	13	8	10	11		9	7			
Lymphocytes, %	57	28	67	67	39	39	63			
C-reactive protein, mg/L	4	1	NA	1	53	203	54			

The reference range of C-reactive protein is 0-10 mg/L. NEC: Necrotizing enterocolitis

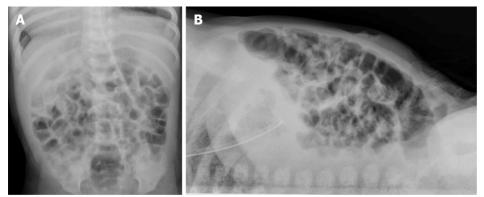

DOI: 10.12998/wjcc.v10.i29.10583 Copyright ©The Author(s) 2022.

Figure 6 Abdominal radiograph series performed at the onset of the second episode of necrotizing enterocolitis. The radiographs demonstrate dilated bowel loops and thickness of the intestinal wall. Free air is absent. A: Anteroposterior view; B: Lateral view.

The second NEC episode

NPO was initiated on POD 28 (DOL 42) when NEC was suspected. The vomiting and bloody stools stopped after NPO was instated, and the patient's condition improved. Additionally, the laboratory findings were normal on POD 32 (DOL 46) and POD 36 (DOL 50), so antibacterial therapy was avoided.

OUTCOME AND FOLLOW-UP

The first NEC episode

The antibiotic course was completed on POD 14 (DOL 28). After the first episode of NEC, the patient was kept NPO until POD 11. Ultrasound signs of NEC were absent on POD 11 (DOL 25), so water intake was allowed on POD 12 and was followed by enteral feeding with a hydrolyzed formula on POD 13 (DOL 27). The patient was fed with expressed BM, which was replaced with hydrolyzed formula for 2-3 feedings a day (because of low BM supply) from POD 22 (DOL 36). Full enteral feeding was achieved on POD 27 (DOL 41) (Figure 3).

The second NEC episode

On POD 39 (DOL 53), the patient showed initial signs of hydropericardium, so pericardial drainage was



performed. Before the pericardial drainage procedure and within 48 h after the procedure, antibacterial prophylaxis with cefuroxime (50 mg/kg) was administered every 8 h according to an internal protocol.

On the second day after the pericardial drainage procedure (DOL 55), CRP increased to 203 mg/L (Table 8). Additionally, ultrasound signs of NEC IIA were still present on the 13th day after NEC onset (DOL 55). Therefore, cefuroxime therapy was continued for 3 d after the pericardial drainage procedure, and the CRP level decreased to 54 mg/L on DOL 57.

Abdominal ultrasound examination performed on the 16th day after NEC onset (DOL 58) showed no signs of NEC, so enteral feeding with hydrolyzed formula was started. Full enteral feeding was achieved by the 25th day after NEC onset (DOL 67).

The patient was discharged on the 55th day after surgical treatment of CHD (DOL 69).

DISCUSSION

This study describes the case of an infant with Ivemark syndrome who underwent palliative surgical treatment of CHD and had two episodes of NEC in different premorbid states. The first NEC episode occurred after significant acute hemodynamic instability during the early postoperative period, at which point the infant had not received prior antibacterial therapy. The second NEC episode developed a month after palliative cardiac surgery with the patient on full enteral nutrition and in a hemodynamically stable state, but with persistent mesenteric hypoperfusion. The patient had a history of antibacterial therapy at the time of the second NEC episode.

In the present study, fecal microbiota profiling based on sequencing of the V4 region of the 16S rRNA gene revealed several interesting features. The infant had a considerably smaller proportion of Bifidobacteriaceae (3.8%) than is usually present in healthy breastfed infants (60%-80%) and infants that are formula fed (40%)[24]. The paucity of Bifidobacteriaceae might have been a result of mixed feeding, but the influence of CHD-related oxygenation issues cannot be ruled out. In fact, Ellis et al[9] reported a decrease in the Bifidobacteriaceae count in the fecal samples of infants with CHD.

Before cardiac surgery, we found a high abundance of Veillonella (Negativicutes) in combination with Escherichia/Shigella (Gammaproteobacteria) on DOL 7. The prevalence of Gammaproteobacteria[2,25] and decreased abundance of Negativicutes [26] are known to be associated with NEC in preterm neonates. Additionally, the combination of Veillonella and Klebsiella (Enterobacteriaceae) has been reported in preterm neonates without NEC[27]. In particular, a high abundance of Veillonella was found in preterm neonates without NEC who did not require antibacterial therapy, while a paucity of Veillonella was observed in infants recovering from NEC[28]. Therefore, according to the results of previous studies, the microbiome findings in the first week of life in the present patient were probably not associated with NEC risk.

Before the first NEC episode, the patient had a high abundance of C. paraputrificum (Clostridium sensu stricto I) (56.1%) in combination with Escherichia/Shigella (24.8%) on DOL 14, while the proportion of Veillonella decreased by 14.5 times. High abundance of Firmicutes is typical in the intestinal microbiome of adults, while in newborns, the prevalent bacteria are Bifidobacteriaceae (Actinobacteria)[29]. In addition, Firmicutes predominance has also been found in infants with CHD[9]. Further, Clostridium bacteria were found to be more common in the feces of bottle-fed infants who underwent hospitalization after birth and premature neonates[30]. The microbiome composition of the patient at the second week of life was not typical for healthy neonates and possibly could predispose him to NEC development after cardiac surgery. We speculate that feeding with exclusive BM would have increased the Bifdobacteriaceae preoperative abundance and the abundance of *Clostridium* would not have been as high.

The significant role of hemodynamic instability in NEC development on the first day after cardiac surgery cannot be excluded in our patient, given the fact that he developed cardiogenic shock that required high doses of inotropes. Accordingly, a significantly high incidence of decreased cardiac output and shock has been previously reported in infants with CHD who developed NEC[8]. Additionally, it has been shown that neonates with CHD and NEC had frequent episodes of hypoxia before the development of NEC[31].

In the present case, the prevalence of C. paraputrificum on DOL 14 could also be associated with the first NEC episode on POD 1 (DOL 15). Shinha and Hadi[32] described a case of intestinal necrosis associated with C. paraputrificum bacteremia in an adult patient with acquired immunodeficiency syndrome. The patient in our case had asplenia, which is also a form of immunodeficiency. Therefore, it might be interesting to explore the role of C. paraputrificum in the pathogenesis of NEC in asplenic patients.

After antibacterial therapy initiation in the early postoperative period, bacterial alpha diversity decreased and the intestinal microbial composition changed at the phylum level: The abundance of Firmicutes decreased to 0.2%, and the proportion of Proteobacteria increased to 99.8%. Gammaproteobacteria (Enterobacteriaceae and Trabusiella) predominance was previously shown to be associated with NEC in preterm neonates^[2]. In our patient, *Clostridium sensu stricto I* predominance resumed at 1 wk and 2 wk after the end of antibacterial therapy (Figure 4 and Table 6). The highest abundance of



Clostridium sensu stricto I (72%) was detected at the onset of the second NEC episode, and could be an etiological factor.

The Clostridium sensu stricto I genus includes more than 30 species [Clostridium butyricum (C. butyricum), Clostridium paraputrificum, Clostridium perfringens, Clostridium disporicum, Clostridium saudiense, etc.] that produce short-chain fatty acids *via* the anaerobic fermentation of carbohydrates. The specific metabolite of *Clostridium sensu stricto I* is butyrate, which is produced from carbohydrates by the phosphotransbutyrylase/butyrate kinase pathway[33]. Butyrate is a principal source of energy for mature colonocytes, which metabolize it via β -oxidation[34]. Butyrate reduces the production of proinflammatory cytokines^[35], inhibits autoantibody production by B-lymphocytes^[36], and affects colonic regulatory T-cell differentiation[37]. For these reasons, specific C. butyricum strains are used as probiotics in Japan, Korea, and China[38].

A number of studies have confirmed the etiological role of *Clostridium sensu stricto I* in the development of NEC in premature infants^[28,39,40]. Infants with late-onset NEC had a significantly higher Escherichia/Shigella abundance six days before NEC onset[41], while early-onset NEC (DOL 22 and earlier) in preterm neonates was found to be related to a higher abundance of Clostridium sensu stricto I (56.4%). Similarly, Rozé et al[40] reported increased abundance of Clostridium sensu stricto I (20.6%) in preterm infants with NEC, but this was lower than the abundance in our term patient at NEC onset. The concentration of butyrate in premature infants with poor intestinal motility can reach toxic levels of 200-300 mM in the proximal colon[42]. This can lower the intestinal pH and potentially cause intestinal mucosal injury, which might play a role in the pathogenesis of NEC[42].

The role of butyrate in NEC pathogenesis is probably associated with its ability to inhibit the proliferation of intestinal stem/progenitor cells located at the base of intestinal crypts[43]. The opposite effect of butyrate on the proliferation of differentiated and stem cells is known as the "butyrate paradox" [44]. The antiproliferative effect of butyrate provides protection from colon carcinogenesis^[44]. This pathway is only realized when the base of the intestinal crypt is exposed to high concentrations of butyrate, but this could result in mucosal damage. Alternatively, the crypt structure may prevent contact between luminal butyrate and progenitor cells[43]. Mature colonocytes at the top of the crypt utilize butyrate and, thereby, decrease its concentration in the crypt. Thus, in the absence of mucosal damage, only a small amount of butyrate reaches the stem cells at the base of the crypt, exerting a beneficial anti-inflammatory and tolerogenic effect on T-regulatory cells and macrophages[43]. Based on these findings, we speculate that the effect of butyrate synthesized by abundant Clostridium sensu stricto I (57.8%) on the damaged intestinal mucosa might have acted as an additional risk factor for NEC in our patient.

The second NEC episode in the present case was associated with the highest abundance of Clostridium sensu stricto I (72.0%) under conditions of persistent diastolic flow reversal. Several studies have shown the dose-dependent effect of butyrate. For instance, high concentrations (8-16 mmol/L) have a toxic effect and induce apoptosis of epithelial cells, increase their permeability, disrupt the barrier function of the intestinal epithelium[45], increase gene expression of the pro-inflammatory cytokine IL-6, and reduce the number of viable cells[46]. A low concentration of butyrate (1-2 mmol/L), on the contrary, reduces the permeability of the intestinal epithelium, improves barrier function[45], and reduces IL-6 gene expression[46].

The high abundance of *Clostridium sensu stricto I* revealed in the patient is not typical for the neonates that could also be associated with bottle-feeding and not exclusive BM feeding of the patient. The increase in Clostridium sensu stricto I abundance in healthy infants from 4 to 12 mo of age is probably associated with the cessation of breast feeding and the start of solid food intake, as these bacteria have the ability to metabolize polysaccharides [47,48]. However, the proportion of Clostridium sensu stricto I in healthy children in the first year of life is not high (2%), and a higher abundance of Bifidobacterium (22.5%), Escherichia/Shigella (11.9%), and Veillonella (5.6%) is more common [48]. It is possible that the continuation of breastfeeding as the main food source after initiation of solid foods may inhibit the growth of Firmicutes capable of producing butyrate^[49]. The predominance of *Clostridium sensu stricto I* in infants is known to be related to maternal antibacterial therapy during delivery, caesarean section, formula and mixed feeding, and stay in the intensive care unit[50]. Appert et al[51] have suggested that the colonization of endospore formers starts during the first months or even days of life, but the endospore community mainly composed of the butyrate-producing Clostridium sensu stricto I only contributes to 0.001% of the total cells.

Many studies have analyzed the role of the intestinal microbiome composition in the development of NEC in premature infants, but there is not enough information on gut microbiome composition in infants with CHD who develop NEC. There is some information on intestinal microbiome composition in infants with CHD without NEC[9,12,13], and several studies have evaluated the role of probiotics in children with CHD[9,10]. Further, Wang et al [52] revealed low alpha diversity of the gut microbiome in the mothers of infants with CHD and distinct overall microbial composition compared with the mothers of infants without CHD. Additionally, Ellis et al[9] revealed alteration of the gut microbiome in infants with CHD without NEC: They found a decrease in the total bacteria, Actinobacteria (predominantly Bifidobacteria), Bacteroidetes, and Enterobacteriaceae, and an increase in Firmicutes (predominantly Enterococci). Infants who underwent CPB had a lower alpha diversity, a high abundance of Proteobacteria and Actinobacteria, and a low level of *Bacteroides* (which also decreased after surgery)[12]. Infants without CHD who underwent surgery without CPB tended to have a higher level of Firmicutes,



represented by families Ruminococcaceae and Lachnospiraceae, to which *Clostridia* of clusters IV and XIVa belong[12]. The findings in the present case partly collaborate with findings in mentioned studies [9,12]: Low bacterial alpha diversity and predominance of Proteobacteria were revealed in the patient on 8th day after cardiac surgery with CPB, but this also could be associated with previous antibacterial therapy of NEC.

A limitation of the present study is the difference in the timing of the microbiological examinations and the timing of 16S rRNA gene-based microbiota profiling. However, the overall results were not affected, as comparison of the results of microbiological examinations and the results of 16S rRNA genebased microbiota profiling was not the main aim of the study.

CONCLUSION

NEC in infants with CHD is a heterogeneous condition, and the risk of NEC in these infants depends on the cardiac anatomy, type of cardiac surgery, early postoperative course, hemodynamic characteristics of the cardiac surgery stages, and antibacterial therapy. Additionally, mesenteric hypoperfusion and intestinal dysbiosis may contribute to NEC development, but their roles need to be clearly elucidated. Further, the influence of hypoxia and persistent mesenteric hypoperfusion on intestinal microbiome formation in infants who undergo palliative cardiac surgery needs further evaluation.

ACKNOWLEDGEMENTS

We would like to thank neonatologists of the Perinatal Centre of Almazov National Medical Research Centre: Kim M, Shemyakina O, Kiseleva N, Guryanova N, Islamova K, Treskina N, Klimenko A, Ti Y, and neonatal nurses for help in the investigation. We thank anonymous reviewers for their very useful comments on the first version of the paper.

FOOTNOTES

Author contributions: Petrova N, Sitkin S, Kaplina A and Kalinina O conceptualized the idea of the article; Kaplina A performed sample collection, contributed to manuscript drafting, and reviewed the literature; Petrova N, Sitkin S and Kalinina O contributed to manuscript drafting; Zaikova E, Ivanov A and Ulyantsev V performed 16S gene-based microbiota profiling; Volkova Y was the patient's cardiologist and analyzed the echocardiography and computed tomography images; Alkhova T, Khavkina M and Fedoseeva T were patient's neonatologists, contributed to clinical data analysis; Latypov A was the patient's cardiac surgeon and contributed to operative data analysis; Nikiforov V was the patient's care specialist and contributed to early postoperative clinical data analysis; Skorobogatova Y performed laboratory testing; Volkova S performed microbiological examinations; Petrova N, Sitkin S, Pervunina T and Kalinina O interpreted clinical data and supervised the manuscript; all authors have read and agreed to the published version of the manuscript.

Supported by the Russian Science Foundation, No. 22-25-00484.

Informed consent statement: Informed consent was obtained from the patient's parent for publication of this report.

Conflict-of-interest statement: The authors report having no potential conflicts of interest.

CARE Checklist (2016) statement: The authors have read the CARE Checklist (2016) and the manuscript was prepared and revised according to the CARE Checklist (2016).

Open-Access: This article is an open-access article that was selected by an in-house editor and fully peer-reviewed by external reviewers. It is distributed in accordance with the Creative Commons Attribution NonCommercial (CC BY-NC 4.0) license, which permits others to distribute, remix, adapt, build upon this work non-commercially, and license their derivative works on different terms, provided the original work is properly cited and the use is non-commercial. See: https://creativecommons.org/Licenses/by-nc/4.0/

Country/Territory of origin: Russia

ORCID number: Aleksandra Kaplina 0000-0001-6939-6961; Ekaterina Zaikova 0000-0003-0584-2330; Artem Ivanov 0000-0002-7997-0637; Yulia Volkova 0000-0003-3505-1062; Tatiana Alkhova 0000-0003-2168-5320; Vladimir Nikiforov 0000-0002-9790-7906; Alexander Latypov 0000-0002-5459-6765; Marina Khavkina 0000-0003-1180-519X; Tatiana Fedoseeva 0000-0002-2332-4150; Tatiana Pervunina 0000-0001-9948-7303; Yulia Skorobogatova 0000-0003-2387-4344; Svetlana Volkova 0000-0001-7902-642X; Vladimir Ulyantsev 0000-0003-0802-830X; Olga Kalinina 0000-0003-1916-5705; Stanislav Sitkin 0000-0003-0331-0963; Natalia Petrova 0000-0002-0479-0850.

Corresponding Author's Membership in Professional Societies: European Crohn's and Colitis Organisation, No. 37495.

S-Editor: Yan JP L-Editor: A P-Editor: Yan JP

REFERENCES

- 1 Duchon J, Barbian ME, Denning PW. Necrotizing Enterocolitis. Clin Perinatol 2021; 48: 229-250 [PMID: 34030811 DOI: 10.1016/j.clp.2021.03.002
- Lindberg TP, Caimano MJ, Hagadorn JI, Bennett EM, Maas K, Brownell EA, Matson AP. Preterm infant gut microbial 2 patterns related to the development of necrotizing enterocolitis. J Matern Fetal Neonatal Med 2020; 33: 349-358 [PMID: 29909714 DOI: 10.1080/14767058.2018.1490719]
- Polin RA, Pollack PF, Barlow B, Wigger HJ, Slovis TL, Santulli TV, Heird WC. Necrotizing enterocolitis in term infants. 3 J Pediatr 1976; 89: 460-462 [PMID: 956975 DOI: 10.1016/s0022-3476(76)80551-3]
- Manuri L, Morelli S, Agati S, Saitta MB, Oreto L, Mandraffino G, Iannace E, Iorio FS, Guccione P. Early hybrid approach and enteral feeding algorithm could reduce the incidence of necrotising enterocolitis in neonates with ductus-dependent systemic circulation. Cardiol Young 2017; 27: 154-160 [PMID: 28281412 DOI: 10.1017/S1047951116000275]
- Spinner JA, Morris SA, Nandi D, Costarino AT, Marino BS, Rossano JW, Shamszad P. Necrotizing Enterocolitis and Associated Mortality in Neonates With Congenital Heart Disease: A Multi-Institutional Study. Pediatr Crit Care Med 2020; 21: 228-234 [PMID: 31568264 DOI: 10.1097/PCC.00000000002133]
- Kelleher ST, McMahon CJ, James A. Necrotizing Enterocolitis in Children with Congenital Heart Disease: A Literature 6 Review. Pediatr Cardiol 2021; 42: 1688-1699 [PMID: 34510235 DOI: 10.1007/s00246-021-02691-1]
- 7 Bubberman JM, van Zoonen A, Bruggink JLM, van der Heide M, Berger RMF, Bos AF, Kooi EMW, Hulscher JBF. Necrotizing Enterocolitis Associated with Congenital Heart Disease: a Different Entity? J Pediatr Surg 2019; 54: 1755-1760 [PMID: 30635129 DOI: 10.1016/j.jpedsurg.2018.11.012]
- McElhinney DB, Hedrick HL, Bush DM, Pereira GR, Stafford PW, Gaynor JW, Spray TL, Wernovsky G. Necrotizing 8 enterocolitis in neonates with congenital heart disease: risk factors and outcomes. Pediatrics 2000; 106: 1080-1087 [PMID: 11061778 DOI: 10.1542/peds.106.5.1080]
- 9 Ellis CL, Bokulich NA, Kalanetra KM, Mirmiran M, Elumalai J, Haapanen L, Schegg T, Rutledge JC, Raff G, Mills DA, Underwood MA. Probiotic administration in congenital heart disease: a pilot study. J Perinatol 2013; 33: 691-697 [PMID: 23599119 DOI: 10.1038/jp.2013.41]
- 10 Umenai T, Shime N, Asahara T, Nomoto K, Itoi T. A pilot study of Bifidobacterium breve in neonates undergoing surgery for congenital heart disease. J Intensive Care 2014; 2: 36 [PMID: 25960878 DOI: 10.1186/2052-0492-2-36]
- 11 Ellis CL, Rutledge JC, Underwood MA. Intestinal microbiota and blue baby syndrome: probiotic therapy for term neonates with cyanotic congenital heart disease. Gut Microbes 2010; 1: 359-366 [PMID: 21468216 DOI: 10.4161/gmic.1.6.14077]
- Salomon J, Ericsson A, Price A, Manithody C, Murry DJ, Chhonker YS, Buchanan P, Lindsey ML, Singh AB, Jain AK. 12 Dysbiosis and Intestinal Barrier Dysfunction in Pediatric Congenital Heart Disease Is Exacerbated Following Cardiopulmonary Bypass. JACC Basic Transl Sci 2021; 6: 311-327 [PMID: 33997519 DOI: 10.1016/j.jacbts.2020.12.012]
- Patterson S, Davis K, Klausner R, Laws J, Boone HH, Shilts MH, Das SR, Creech CB. Gastrointestinal microbiota 13 diversity and clinical outcomes in congenital heart disease. Crit Care Med 2020; 48: 68 [DOI: 10.1097/01.ccm.0000619040.61766.26
- Ferguson LP, Gandiya T, Kaselas C, Sheth J, Hasan A, Gabra HO. Gastrointestinal complications associated with the surgical treatment of heart disease in children. J Pediatr Surg 2017; 52: 414-419 [PMID: 27916446 DOI: 10.1016/j.jpedsurg.2016.10.052
- 15 Mishra S. Cardiac and Non-Cardiac Abnormalities in Heterotaxy Syndrome. Indian J Pediatr 2015; 82: 1135-1146 [PMID: 26612104 DOI: 10.1007/s12098-015-1925-x]
- 16 Ivemark BI. Implications of agenesis of the spleen on the pathogenesis of conotruncus anomalies in childhood; an analysis of the heart malformations in the splenic agenesis syndrome, with fourteen new cases. Acta Paediatr Suppl (Upps) 1955; 44: 7-110 [PMID: 13292296 DOI: 10.1111/j.1651-2227.1955.tb04287.x]
- Noack F, Sayk F, Ressel A, Berg C, Gembruch U, Reusche E. Ivemark syndrome with agenesis of the corpus callosum: a 17 case report with a review of the literature. Prenat Diagn 2002; 22: 1011-1015 [PMID: 12424766 DOI: 10.1002/pd.458]
- 18 Kliegman RM, Walsh MC. Neonatal necrotizing enterocolitis: pathogenesis, classification, and spectrum of illness. Curr Probl Pediatr 1987; 17: 213-288 [PMID: 3556038 DOI: 10.1016/0045-9380(87)90031-4]
- 19 Dorofeeva EI, Podurovskaya YuL, Burov AA, Ryumina II, Narogan MV, Grosheva EV, Ionov OV, Balashova EN, Kirtbaya AR, Degtyarev DN. Diagnostics and conservative treatment of newborns with necrotizing enterocolitis. 2014. Available from: https://www.mrckb.ru/files/nek.pdf
- National Association of Specialists for the Control of Healthcare-Associated Infections. Prevention of surgical site 20 infection. Clinical practice guideline. 2018. Available from: http://antimicrob.net/wp-content/uploads/2018-Profilaktika-IOKHV.pdf
- 21 Gertler R, Gruber M, Wiesner G, Grassin-Delyle S, Urien S, Tassani-Prell P, Martin K. Pharmacokinetics of cefuroxime in infants and neonates undergoing cardiac surgery. Br J Clin Pharmacol 2018; 84: 2020-2028 [PMID: 29761538 DOI: 10.1111/bcp.13632
- Ministry of Health of the Russian Federation. Instructions for the medical use of the medicine Ampicillin + Sulbactam. 22 2018 Preprint
- 23 Shabalov NP. Medicines used to treat neonates. In: Volodin NN. Neonatology. National guidelines. Moscow: GEOTAR-



Media, 2009: 813-833

- 24 Tannock GW, Lawley B, Munro K, Gowri Pathmanathan S, Zhou SJ, Makrides M, Gibson RA, Sullivan T, Prosser CG, Lowry D, Hodgkinson AJ. Comparison of the compositions of the stool microbiotas of infants fed goat milk formula, cow milk-based formula, or breast milk. Appl Environ Microbiol 2013; 79: 3040-3048 [PMID: 23455335 DOI: 10.1128/AEM.03910-12]
- Petrova NA, Kaplina AV, Khavkin AI, Pervunina TM, Komlichenko EV, Nikiforov VG, Sitkin SI. Necrotizing 25 enterocolitis: current concepts of etiopathogenesis with an emphasis on microbiome and metabolomics. Vopr prakt pediatr 2021; 16: 98-105 [DOI: 10.20953/1817-7646-2021-4-98-105]
- Warner BB, Deych E, Zhou Y, Hall-Moore C, Weinstock GM, Sodergren E, Shaikh N, Hoffmann JA, Linneman LA, 26 Hamvas A, Khanna G, Rouggly-Nickless LC, Ndao IM, Shands BA, Escobedo M, Sullivan JE, Radmacher PG, Shannon WD, Tarr PI. Gut bacteria dysbiosis and necrotising enterocolitis in very low birthweight infants: a prospective case-control study. Lancet 2016; 387: 1928-1936 [PMID: 26969089 DOI: 10.1016/S0140-6736(16)00081-7]
- 27 Hui Y, Smith B, Mortensen MS, Krych L, Sørensen SJ, Greisen G, Krogfelt KA, Nielsen DS. The effect of early probiotic exposure on the preterm infant gut microbiome development. Gut Microbes 2021; 13: 1951113 [PMID: 34264803 DOI: 10.1080/19490976.2021.1951113]
- Fu CY, Li LQ, Yang T, She X, Ai Q, Wang ZL. Autoinducer-2 May Be a New Biomarker for Monitoring Neonatal 28 Necrotizing Enterocolitis. Front Cell Infect Microbiol 2020; 10: 140 [PMID: 32373545 DOI: 10.3389/fcimb.2020.00140]
- 29 Mariat D, Firmesse O, Levenez F, Guimarães V, Sokol H, Doré J, Corthier G, Furet JP. The Firmicutes/Bacteroidetes ratio of the human microbiota changes with age. BMC Microbiol 2009; 9: 123 [PMID: 19508720 DOI: 10.1186/1471-2180-9-123]
- 30 Penders J, Thijs C, Vink C, Stelma FF, Snijders B, Kummeling I, van den Brandt PA, Stobberingh EE. Factors influencing the composition of the intestinal microbiota in early infancy. Pediatrics 2006; 118: 511-521 [PMID: 16882802 DOI: 10.1542/peds.2005-2824]
- 31 van der Heide M, Mebius MJ, Bos AF, Roofthooft MTR, Berger RMF, Hulscher JBF, Kooi EMW. Hypoxic/ischemic hits predispose to necrotizing enterocolitis in (near) term infants with congenital heart disease: a case control study. BMC Pediatr 2020; 20: 553 [PMID: 33287760 DOI: 10.1186/s12887-020-02446-6]
- 32 Shinha T, Hadi C. Clostridium paraputrificum Bacteremia Associated with Colonic Necrosis in a Patient with AIDS. Case Rep Infect Dis 2015; 2015: 312919 [PMID: 25692054 DOI: 10.1155/2015/312919]
- 33 Louis P, Flint HJ. Formation of propionate and butyrate by the human colonic microbiota. Environ Microbiol 2017; 19: 29-41 [PMID: 27928878 DOI: 10.1111/1462-2920.13589]
- Donohoe DR, Garge N, Zhang X, Sun W, O'Connell TM, Bunger MK, Bultman SJ. The microbiome and butyrate regulate 34 energy metabolism and autophagy in the mammalian colon. Cell Metab 2011; 13: 517-526 [PMID: 21531334 DOI: 10.1016/j.cmet.2011.02.018]
- Hamer HM, Jonkers D, Venema K, Vanhoutvin S, Troost FJ, Brummer RJ. Review article: the role of butyrate on colonic function. Aliment Pharmacol Ther 2008; 27: 104-119 [PMID: 17973645 DOI: 10.1111/j.1365-2036.2007.03562.x]
- 36 Sanchez HN, Moroney JB, Gan H, Shen T, Im JL, Li T, Taylor JR, Zan H, Casali P. B cell-intrinsic epigenetic modulation of antibody responses by dietary fiber-derived short-chain fatty acids. Nat Commun 2020; 11: 60 [PMID: 31896754 DOI: 10.1038/s41467-019-13603-6]
- Furusawa Y, Obata Y, Fukuda S, Endo TA, Nakato G, Takahashi D, Nakanishi Y, Uetake C, Kato K, Kato T, Takahashi M, Fukuda NN, Murakami S, Miyauchi E, Hino S, Atarashi K, Onawa S, Fujimura Y, Lockett T, Clarke JM, Topping DL, Tomita M, Hori S, Ohara O, Morita T, Koseki H, Kikuchi J, Honda K, Hase K, Ohno H. Commensal microbe-derived butyrate induces the differentiation of colonic regulatory T cells. Nature 2013; 504: 446-450 [PMID: 24226770 DOI: 10.1038/nature12721
- 38 Cassir N, Benamar S, La Scola B. Clostridium butyricum: from beneficial to a new emerging pathogen. Clin Microbiol Infect 2016; 22: 37-45 [PMID: 26493849 DOI: 10.1016/j.cmi.2015.10.014]
- Romano-Keeler J, Shilts MH, Tovchigrechko A, Wang C, Brucker RM, Moore DJ, Fonnesbeck C, Meng S, Correa H, 39 Lovvorn HN 3rd, Tang YW, Hooper L, Bordenstein SR, Das SR, Weitkamp JH. Distinct mucosal microbial communities in infants with surgical necrotizing enterocolitis correlate with age and antibiotic exposure. PLoS One 2018; 13: e0206366 [PMID: 30365522 DOI: 10.1371/journal.pone.0206366]
- 40 Rozé JC, Ancel PY, Lepage P, Martin-Marchand L, Al Nabhani Z, Delannoy J, Picaud JC, Lapillonne A, Aires J, Durox M, Darmaun D, Neu J, Butel MJ; Nutrition EPIPAGE 2 study group; EPIFLORE Study Group. Nutritional strategies and gut microbiota composition as risk factors for necrotizing enterocolitis in very-preterm infants. Am J Clin Nutr 2017; 106: 821-830 [PMID: 28659297 DOI: 10.3945/ajcn.117.152967]
- Zhou Y, Shan G, Sodergren E, Weinstock G, Walker WA, Gregory KE. Longitudinal analysis of the premature infant 41 intestinal microbiome prior to necrotizing enterocolitis: a case-control study. PLoS One 2015; 10: e0118632 [PMID: 25741698 DOI: 10.1371/journal.pone.0118632]
- 42 Cummings JH, Pomare EW, Branch WJ, Naylor CP, Macfarlane GT. Short chain fatty acids in human large intestine, portal, hepatic and venous blood. Gut 1987; 28: 1221-1227 [PMID: 3678950 DOI: 10.1136/gut.28.10.1221]
- Kaiko GE, Ryu SH, Koues OI, Collins PL, Solnica-Krezel L, Pearce EJ, Pearce EL, Oltz EM, Stappenbeck TS. The 43 Colonic Crypt Protects Stem Cells from Microbiota-Derived Metabolites. Cell 2016; 165: 1708-1720 [PMID: 27264604 DOI: 10.1016/j.cell.2016.05.018]
- Salvi PS, Cowles RA. Butyrate and the Intestinal Epithelium: Modulation of Proliferation and Inflammation in Homeostasis and Disease. Cells 2021; 10 [PMID: 34359944 DOI: 10.3390/cells10071775]
- Peng L, He Z, Chen W, Holzman IR, Lin J. Effects of butyrate on intestinal barrier function in a Caco-2 cell monolayer 45 model of intestinal barrier. Pediatr Res 2007; 61: 37-41 [PMID: 17211138 DOI: 10.1203/01.pdr.0000250014.92242.f3]
- 46 Liu J, Zhu H, Li B, Lee C, Alganabi M, Zheng S, Pierro A. Beneficial effects of butyrate in intestinal injury. J Pediatr Surg 2020; 55: 1088-1093 [PMID: 32234318 DOI: 10.1016/j.jpedsurg.2020.02.036]
- Bäckhed F, Roswall J, Peng Y, Feng Q, Jia H, Kovatcheva-Datchary P, Li Y, Xia Y, Xie H, Zhong H, Khan MT, Zhang J, Li J, Xiao L, Al-Aama J, Zhang D, Lee YS, Kotowska D, Colding C, Tremaroli V, Yin Y, Bergman S, Xu X, Madsen L,



Kristiansen K, Dahlgren J, Wang J. Dynamics and Stabilization of the Human Gut Microbiome during the First Year of Life. Cell Host Microbe 2015; 17: 690-703 [PMID: 25974306 DOI: 10.1016/j.chom.2015.04.004]

- 48 Guo M, Miao M, Wang Y, Duan M, Yang F, Chen Y, Yuan W, Zheng H. Developmental differences in the intestinal microbiota of Chinese 1-year-old infants and 4-year-old children. Sci Rep 2020; 10: 19470 [PMID: 33173227 DOI: 10.1038/s41598-020-76591-4]
- 49 Pannaraj PS, Li F, Cerini C, Bender JM, Yang S, Rollie A, Adisetiyo H, Zabih S, Lincez PJ, Bittinger K, Bailey A, Bushman FD, Sleasman JW, Aldrovandi GM. Association Between Breast Milk Bacterial Communities and Establishment and Development of the Infant Gut Microbiome. JAMA Pediatr 2017; 171: 647-654 [PMID: 28492938 DOI: 10.1001/jamapediatrics.2017.0378]
- Moore RE, Townsend SD. Temporal development of the infant gut microbiome. Open Biol 2019; 9: 190128 [PMID: 50 31506017 DOI: 10.1098/rsob.190128]
- Appert O, Garcia AR, Frei R, Roduit C, Constancias F, Neuzil-Bunesova V, Ferstl R, Zhang J, Akdis C, Lauener R, 51 Lacroix C, Schwab C. Initial butyrate producers during infant gut microbiota development are endospore formers. Environ Microbiol 2020; 22: 3909-3921 [PMID: 32686173 DOI: 10.1111/1462-2920.15167]
- 52 Wang T, Chen L, Huang P, Yang T, Zhang S, Zhao L, Ye Z, Luo L, Qin J. Association of maternal gut microbiota and plasma metabolism with congenital heart disease in offspring: a multi-omic analysis. Sci Rep 2021; 11: 5339 [PMID: 33674681 DOI: 10.1038/s41598-021-84901-7]





Published by Baishideng Publishing Group Inc 7041 Koll Center Parkway, Suite 160, Pleasanton, CA 94566, USA Telephone: +1-925-3991568 E-mail: bpgoffice@wjgnet.com Help Desk: https://www.f6publishing.com/helpdesk https://www.wjgnet.com

